#### **Dermatology of the Face**

Gregory G. Messenger, M.D.

#### Financial Disclosure

Speaker, Gregory Messenger, MD, has a financial interest and affiliation with Messenger Dermatology, a division of Compass Health, where he is employed as a dermatologist.

#### Sunscreen

- Photoprotection
- 1. Clothing
- 2. Sunscreens
  - 30 SPF (sun protective factor) all year long, summer and winter, cloudy day/bright day, hot day/cold day
  - Extrinsic aging caused by ultraviolet light
  - Intrinsic aging natural aging process





#### Vitamin D



7 minutes of sun exposure with sunscreen supplies the daily allowance of Vitamin D.

Dehydrocholesterol (epidermal) absorbs UVB → Vitamin D3 (cholecalciferol) → hydroxylated by liver, forms 25-(OH)D3 → hydroxylated by kidney, forms 1, 25(OH)2D3 (calcitriol, active form).

#### Seboherric Keratosis

- Seborrheic keratoses on sun exposed skin
- Double covered areas are non-sun exposed skin with no seborrheic keratoses
- Sun exposure is the most significant contributing factor to the aging process of the skin

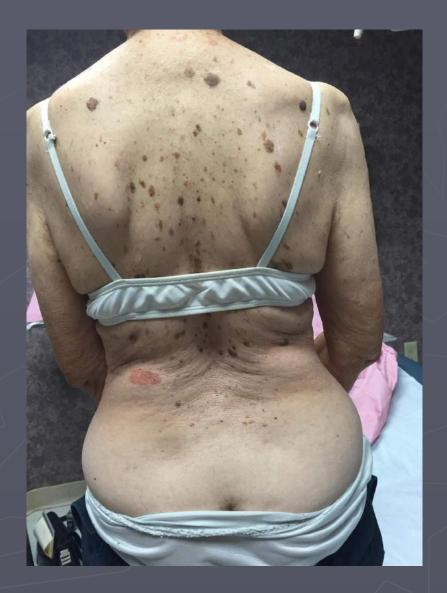

### Psoriasis

Papulosquamous eruption
 Most likely psoriasis
 Oftentimes a blend of seborrheic dermatitis, nicknamed sebopsoriasis
 Caused by Interleuken 17

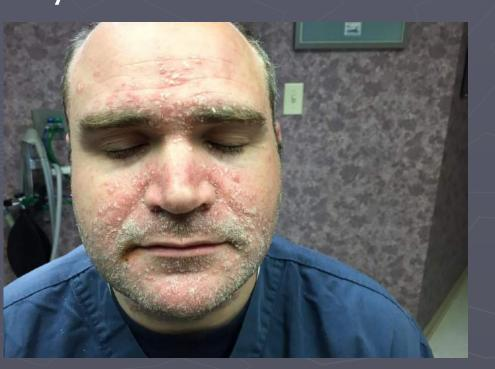

## H & E Staining

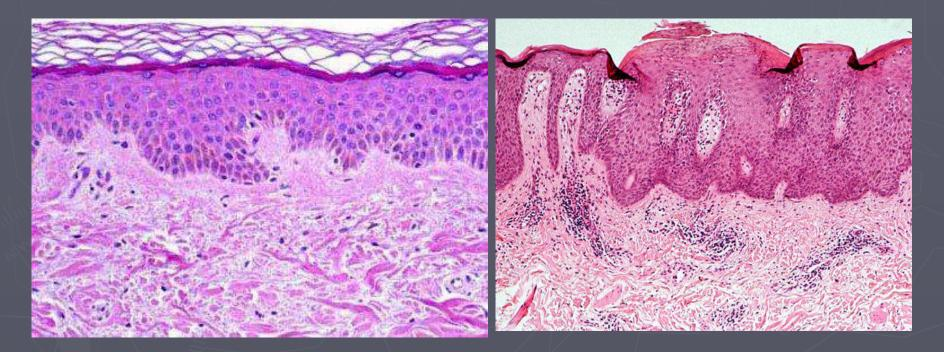

#### H&E stain of normal skin

#### **H&E stain of psoriasis**

## **Seborrheic Dermatitis**

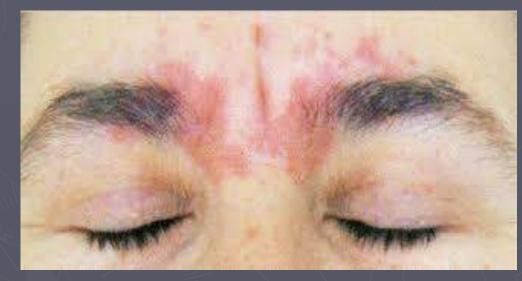

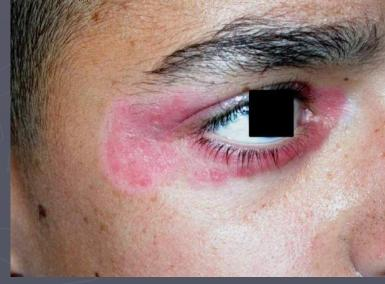

#### **Seborrheic Dermatitis**

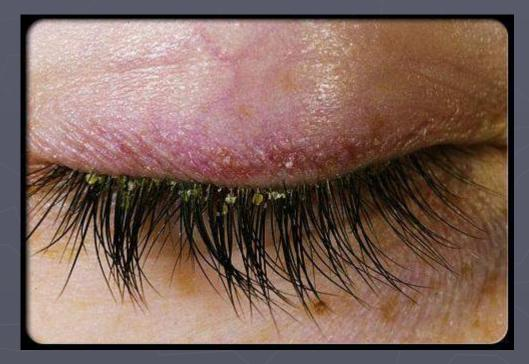

#### **Eyelid Dermatitis**

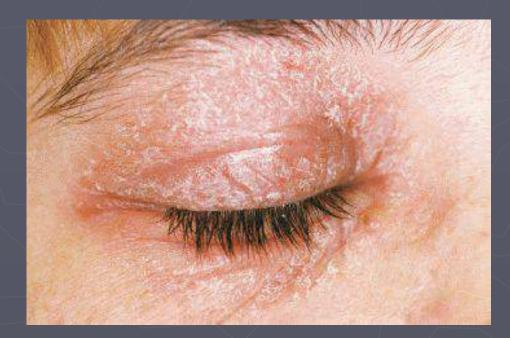



#### Papulosquamous eruption most likely eczema

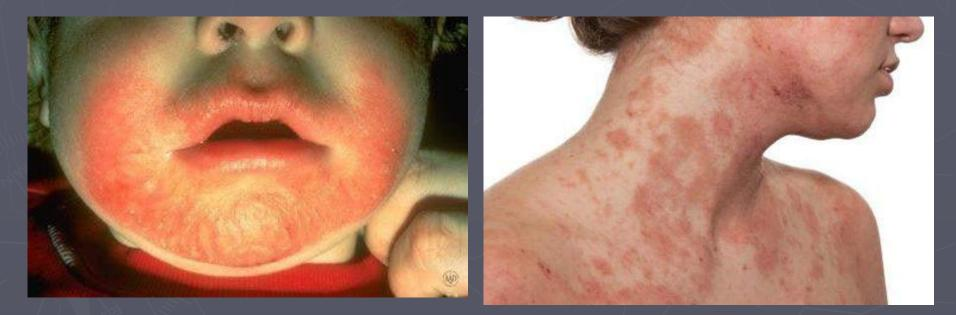

#### **Tinea Faciei**

#### Papulosquamous eruption most likely fungus

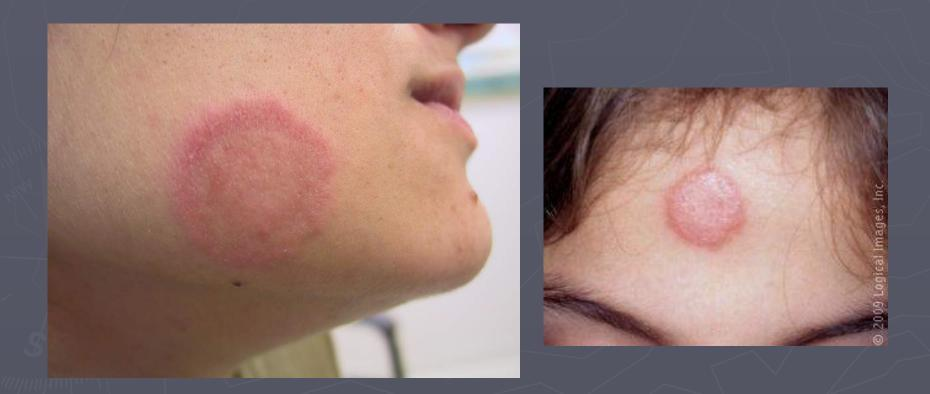

#### **Nevus Simplex**

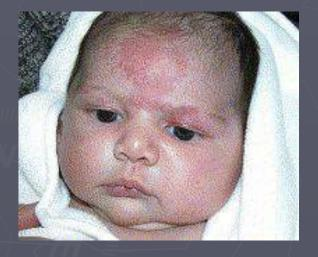

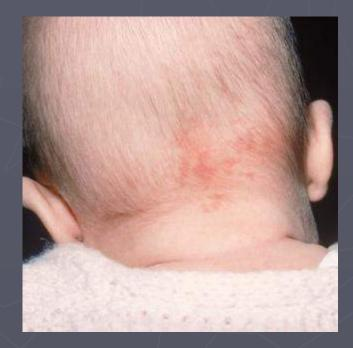

#### **Vascular Lesions**

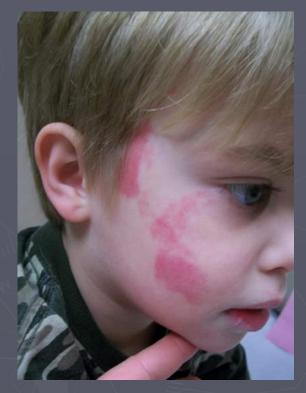

Port Wine Stain

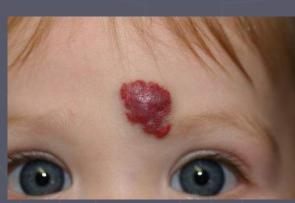

Strawberry Hemangioma Beta Blockers



Sturge-Weber Syndrome

#### **Port Wine Stain**

#### Capillary AV Malformation

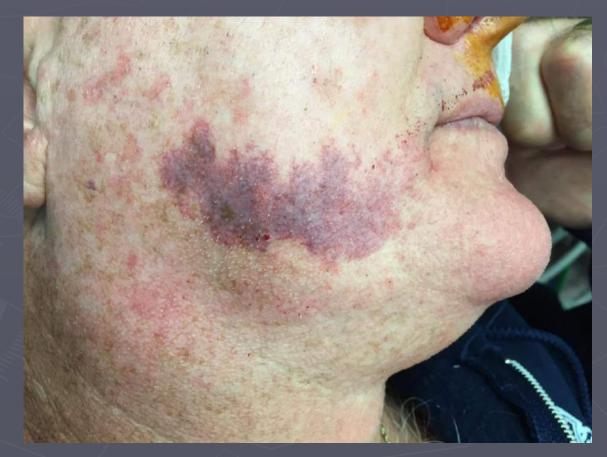

#### Rosacea

# Pimples Telangectasia Rhinophyma

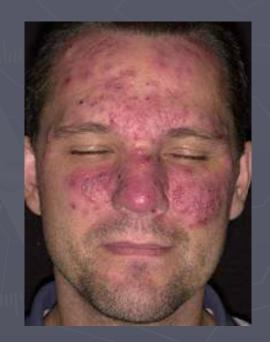

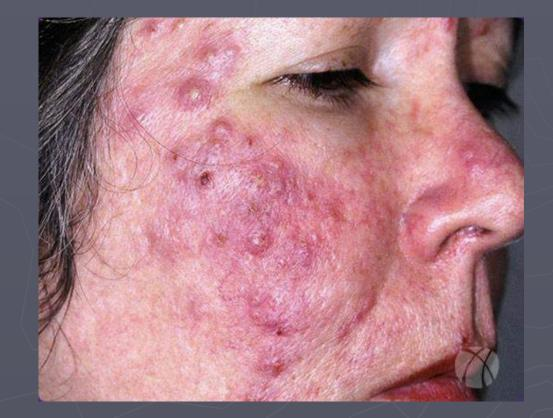

## Rhinophyma

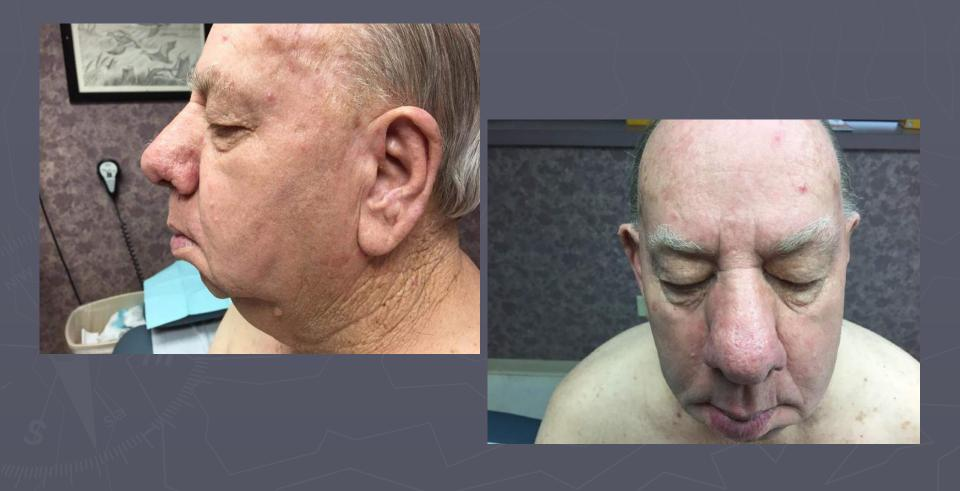

## Blepharitis

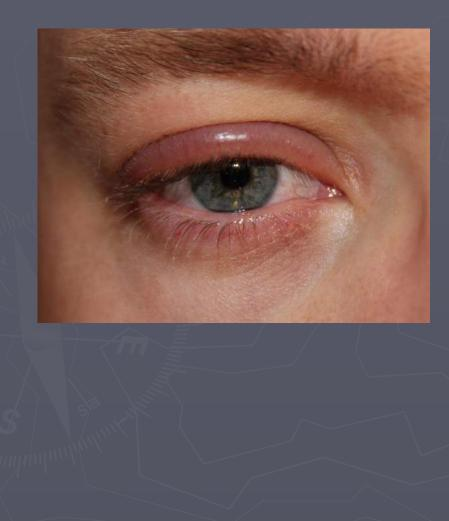

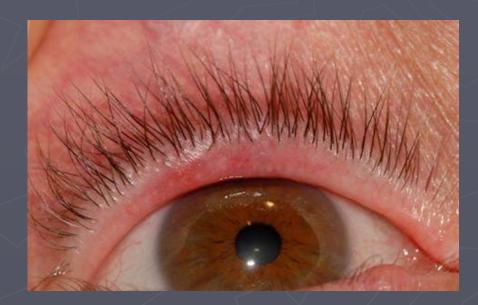

#### **Molluscum Contagiosum**

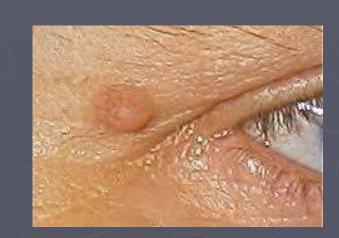

## Wart

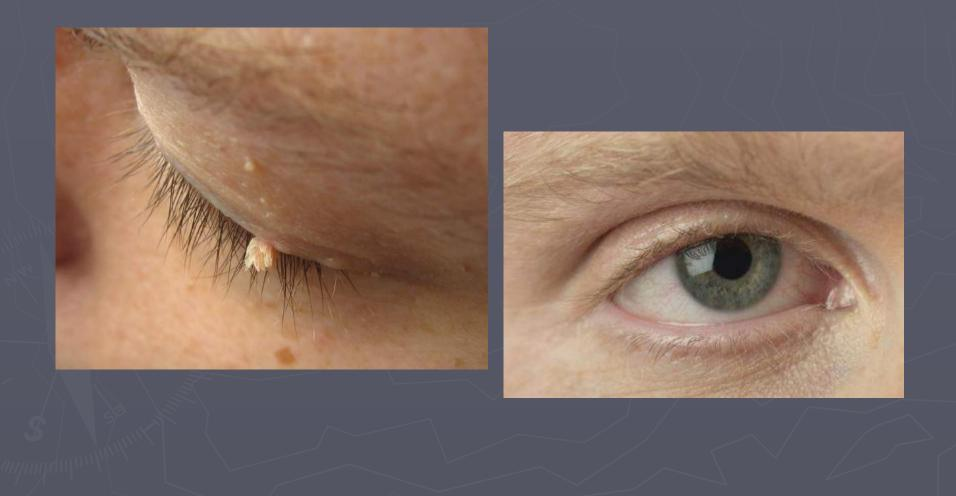

#### Seborrheic Keratosis

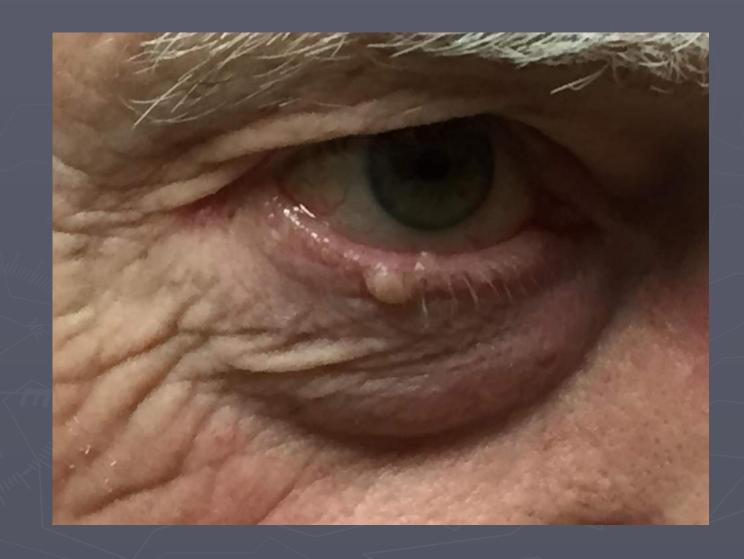

## Syringoma

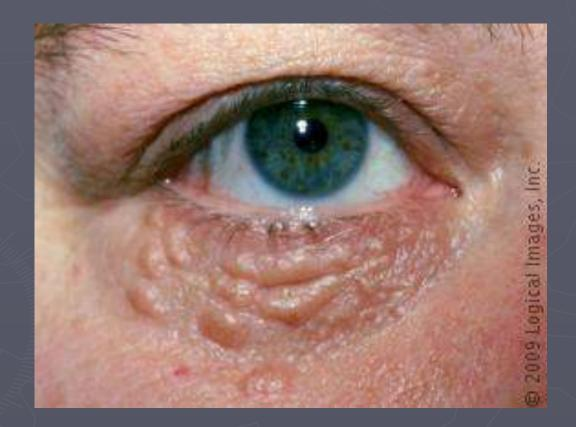

#### Alopecia Areata of the eyelid

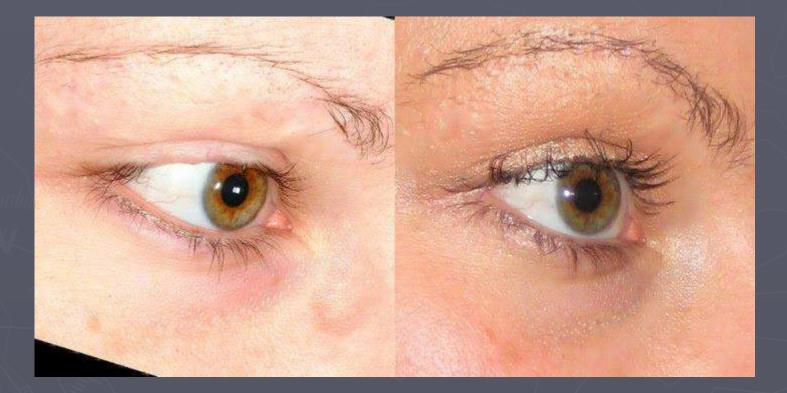

#### Cicatrial Pemphoid with Symblepharon

- Three target antigens seen in cicatricial pemphigoid –
  - BPAG2, laminin-5, and A6B4 integrin
- Autoantibody to  $B4 \rightarrow CP$  (ocular), B4 mutation  $\rightarrow$  JEB with pyloric atresia

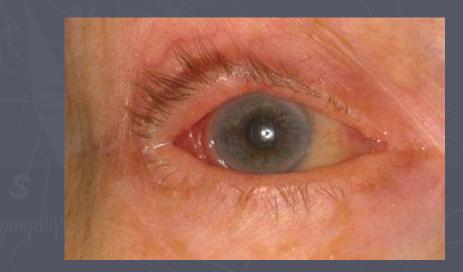

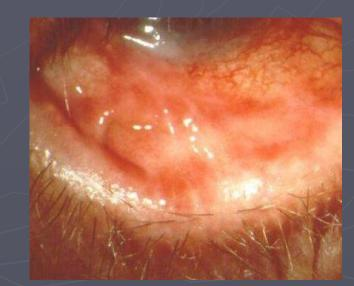

## Hidrocystoma

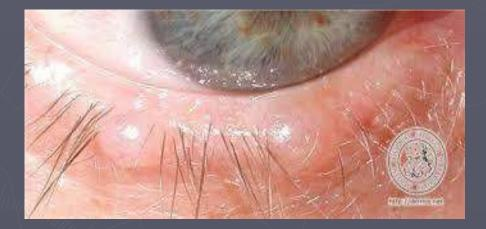

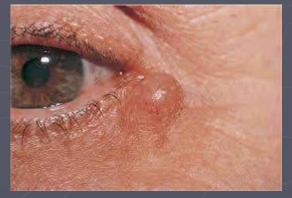

#### **Herpes Simplex**

#### Treatment

- Acylcovir
- Refer to ophthalmologist for treatment

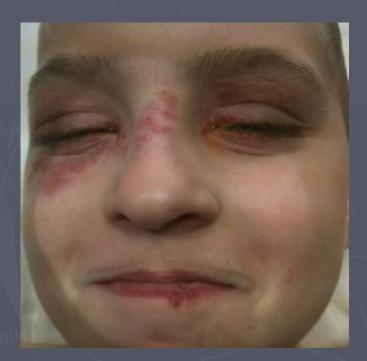

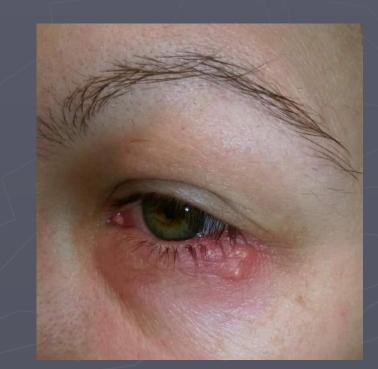

#### **Herpes Zoster**

Presents as chicken pox – Varicella Zoster Virus Human herpes virus type 3 (HHV-3) ▶ 99% of the population have the antibodies Second presentation is as Herpes Zoster Treatment is designed to prevent postherpetic neuralgia Acylovir 800 mg q. 3 hours while awake Systemic steroids for age 50 to 55 Neurontin 300 mg h.s.

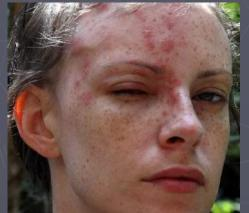

#### Zostavax

Prevents 50% of the occurrence of Herpes Zoster outbreaks
66% less pain with possible breakout
Approved for 60 years of age and above

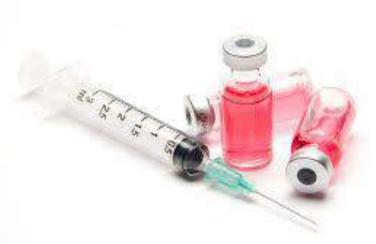

#### **Purpura** Solar or Steroid Induced

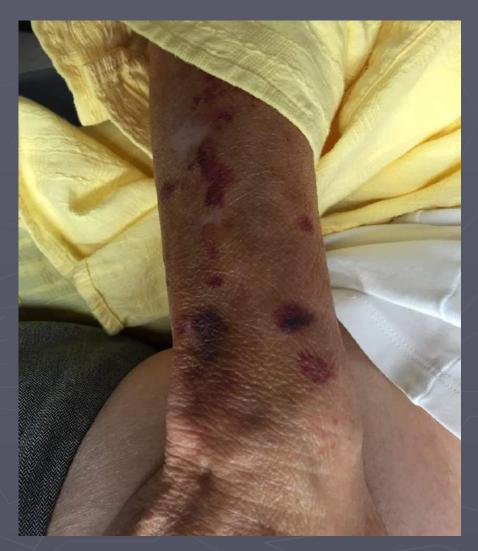

#### **Steroid Induced Purpura**

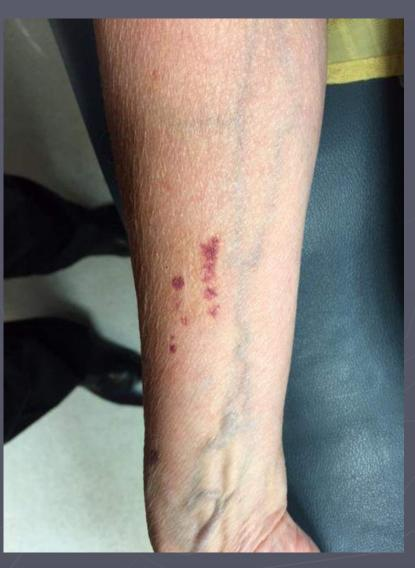

## **Actinic Keratosis**

Treatment Efudex Liquid Nitrogen Curettage Aldara cream Prevention Photo protection Sunscreens Clothing

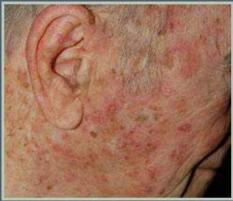

## Squamous Cell Carcinoma

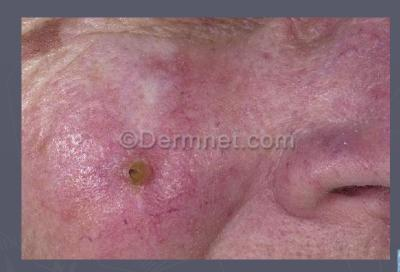

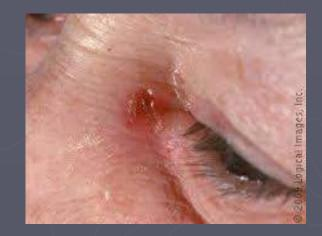

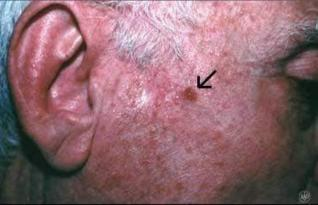

#### **Basal Cell Carcinoma**

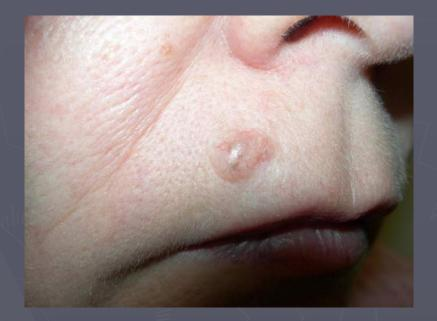

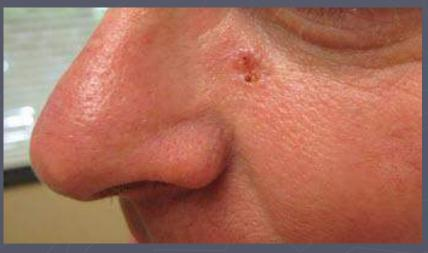

## Basal Cell Carcinoma Post treatment with radiation

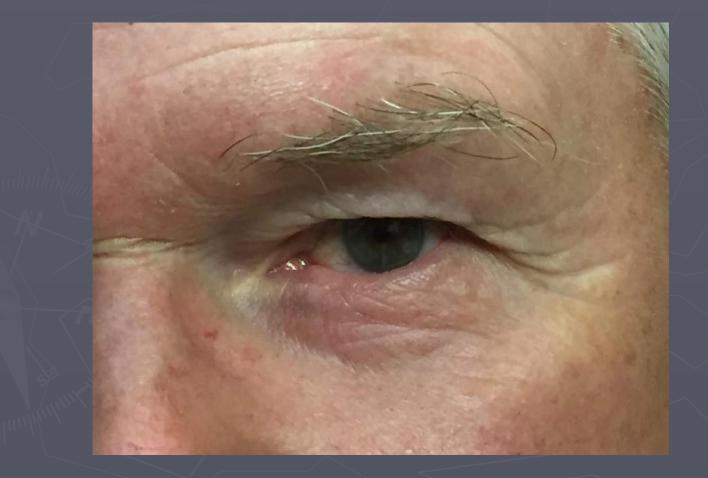

#### Melanoma

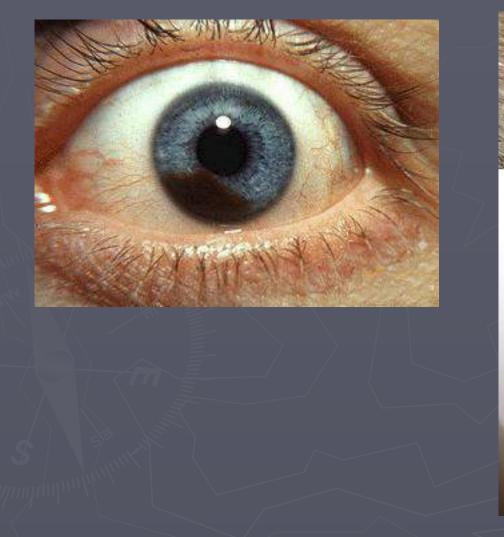

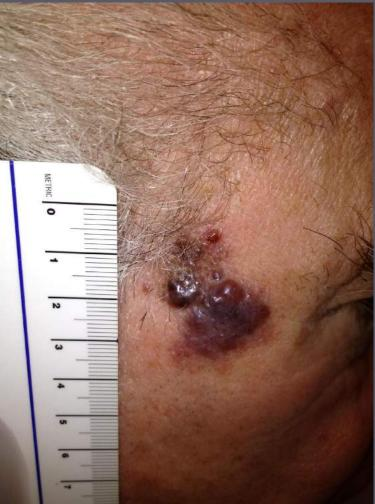

### Melanoma

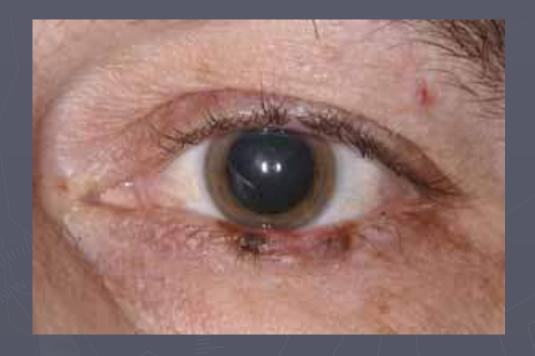

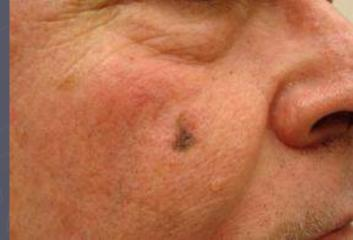

## **Classes of Immunotherapies**

#### CTLA-4 Inhibitors

Ipilimumab

#### MAP Kinase Pathway Inhibitors

- BRAF Inhibitors
  - Vemurafenib
  - Dabrafenib
- MEK Inhibitors
  - Trametinib

#### PD-1 Inhibitors

NivolumabPembrolizumab

## When is a sentinel lymph node biopsy indicated?

## Breslow depth >1mm with clinically negative nodal basin

- NCCN recommends against SLNB for MIS or melanoma less than 1.0mm in thickness
  - ~5% chance of positive SNLB at depth of 1mm

#### Breslow depth 0.76mm-1.0mm

- Presence of adverse features
  - Positive deep margins, lymphovascular invasion, age < 40 years, significant vertical growth phase, increased mitotic rate</p>
- Presence of regression (controversial)

Breslow depth >4mm with clinically negative nodal basin

#### **Lisch Nodules**

#### Seen in neurofibromatosis

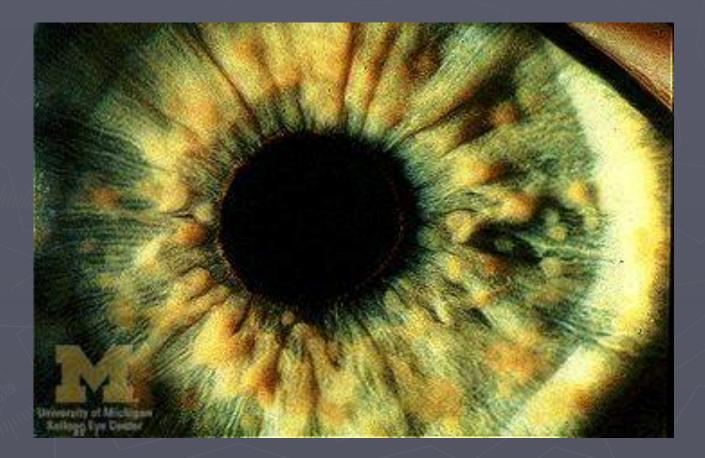

#### **Discoid Lupus Erythematosus**

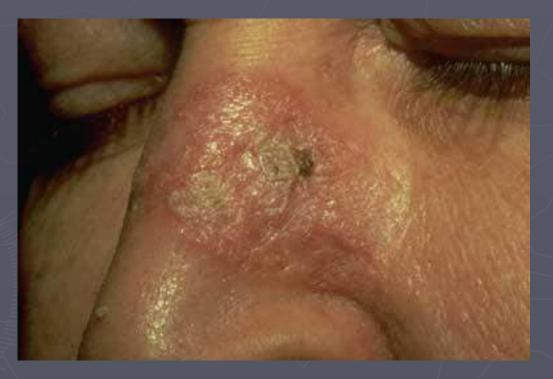

## Subacute Cutaneous Lupus Erythematosus

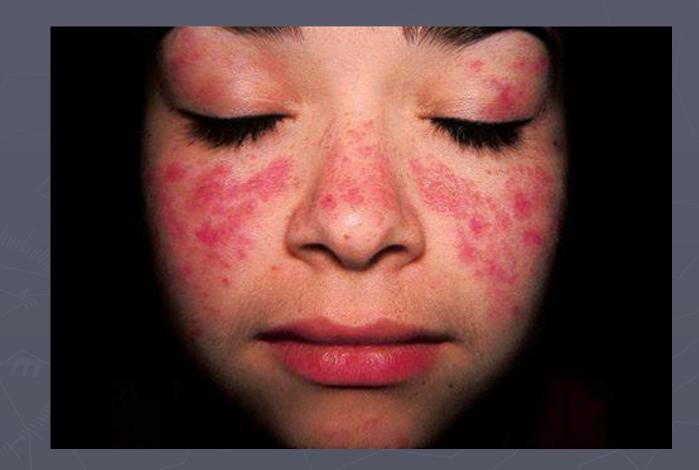

#### Drug Induced Subacute Cutaneous Lupus Erythematosus

#### Flared with Sun exposure

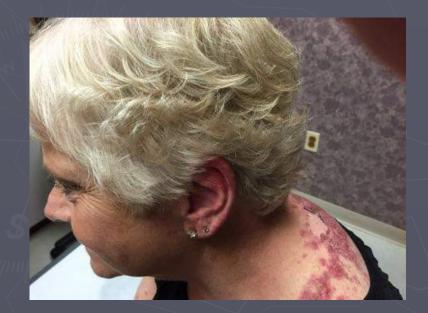

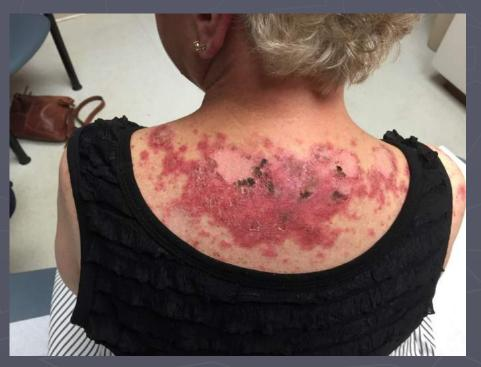

#### **Cleared SCLE**

Cleared with:
Discontinuation of offending drug
Topical systemic steroid
Sun avoidance

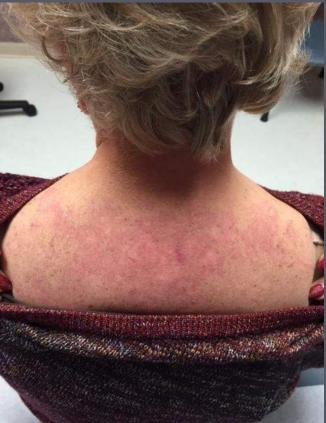

## Vitiligo repigmentation

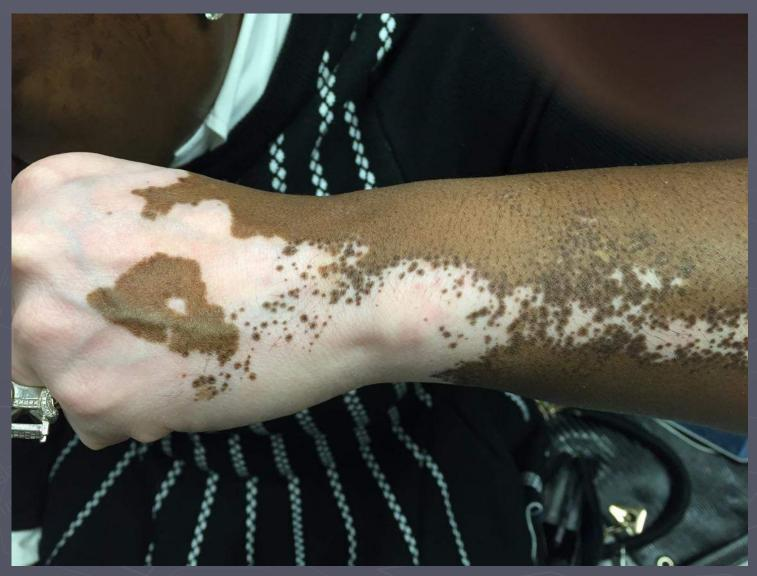

#### **Injectables and Fillers**

Rare complication of intralesional injections of fillers and steroids is the retrograde flow into the ophthalmic artery which could lead to blindness.

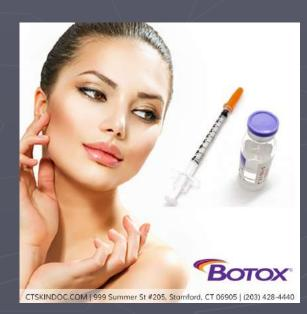

#### **Circulation of Periocular Area**

